

**International Journal of Medicine** 

Website: www.sciencepubco.com/index.php/IJM doi: 10.14419/ijm.v4i1.5709 **Research paper** 



## Effect of Annona muricata pre-treatment on liver synthetic ability, kidney function and hematological parameters in dimethylnitrosamine (DMN)-administered rats

Usunobun Usunomena <sup>1</sup>\*, Okolie P. Ngozi <sup>2</sup>

<sup>1</sup>Department of Basic Sciences (Biochemistry Unit), Faculty of Basic and Applied Sciences, Benson, Idahosa University, P.M.B. 1100, Benin City, Edo state, Nigeria <sup>2</sup>Department of Biochemistry, Faculty of Life Sciences, University of Benin, Benin City, Nigeria. \*Corresponding author E-mail:uusunobun@biu.edu.ng

#### Abstract

**Background:**Dimethylnitrosamine (DMN) is a potent hepatotoxin, carcinogen and mutagen which exerts carcinogenic effects and induces hepatic necrosis in experimental animals through metabolic activation by CYP2E1. This study thus evaluated efficacies of *Annona muricata* pre-treatment on acute dimethylnitrosamine (DMN)-induced anemia and biochemical alterations in male albino rats.

**Methods:**Four (4) groups of six (6) rats each were used for the study. Group 1 served as control and was untreated, group 2 and 3 were pre-treated with 400mg/kg *Annona muricata* ethanol leaf extract for one week while group 3 and 4 each received single dose of 20mg/kg DMN (orally) after one week. The rats were sacrificed 48hrs after DMN administration.

**Results:**In rats administered 20mg/kg DMN, toxicty was clearly shown by decreased activities of serum liver synthetic molecules namely total protein, albumin, increased total bilirubin, increased kidney parameters such as creatinine and urea as well as decreased body weight gain. The toxic effect of DMN was also indicated by significantly decreased levels of red blood cells (RBC), hemoglobin (Hb), packed cell volume (PCV), white blood cells (WBC) and platelet count (Plt count). However, in rats pre-treated with 400mg/kg *Annona muricata* prior to DMN administration, there were significant reversals in the activities of serum liver synthetic molecules, kidney profiles, and hematological parameters when compared to DMN-alone administered rats.

Conclusion: Annona muricata pre-treatment exhibited in vivo protective and anti-anemic effects against DMN-induced injury.

Keywords: Annona Muricata; Anaemia; Dimethylnitrosamine; Liver Synthetic Ability; Rats.

## 1. Introduction

Dimethylnitrosamine (DMN), a liver toxicant, is a member of a family of extremely potent carcinogens, the N-nitrosamines (U.S. EPA 2002). It is generated from the *in situ* reaction of dimethylamine (DMA) with monochloroamine in the disinfection process or the nitrosation of DMA by nitrite (Gerecke & Sedlak 2003).

Annona muricata is known as soursop in English-speaking countries and is referred to by numerous common names (Blench & Dendo 2007). Soursop trees are widespread in the tropics and frost-free sub-tropics of the world (Morton 1973). Many bioactive compounds and phytochemicals including flavonoids, saponins, alkaloids and tannins have been found in Annona muricata (Usunobun et al. 2015, Usunobun & Okolie 2015). Research on Annona muricata have shown that a novel set of phytochemicals (Annonaceous acetogenins) found in the leaves, seeds and stem are cytotoxic against various cancer cells (Chang 2001, Liaw et al. 2002). This study hope to ascertain the protective effect of Annona muricata on kidney function, hematology parameters and liver synthetic molecules in DMN administered rats.

## 2. Materials and methods

# **2.1.** Collection, identification, preparation and extraction of plant leaves

Annona muricata leaves were collected from the tree in Upper Sakponba, Benin City, Edo state, Nigeria and thereafter identified by a Botanist in Benson Idahosa University, Benin City, Edo State. The leaves after separation from stalk were washed, airdried at room temperature and then pulverized, crushed into fine powder and weighed.

Annona muricata ethanolic extract was prepared by soaking 300g of the dry powdered plant leaves in 1 litre of absolute ethanol at room temperature for two (2) days. The extract was then filtered using Whatmann filter paper No. 42 (125mm) followed by cotton wool. The filtrate was thereafter reduced to one-tenth its volume using a rotary evaporator with the water bath set at 60°C and then finally freeze dried. The dried residue (crude extract) was then stored at 4°C. Before use, portions of Annona muricata ethanolic leaf extract were weighed and reconstituted in distilled water and administered orally.



Copyright © 2016UsunobunUsunomena, Okolie P. Ngozi. This is an open access article distributed under the <u>Creative Commons Attribution</u> <u>License</u>, which permits unrestricted use, distribution, and reproduction in any medium, provided the original work is properly cited.

#### 2.2. Experimental animals, DMN and extract administration

Male wistar albino rats divided into four (4) groups of six (6) rats each, weighing between 160-195g were obtained from the Animal Unit facility of the University of Ibadan, Oyo state, Nigeria and housed in wooden cages in the animal house of the Department of Biochemistry, University of Benin. The rats were maintained under controlled environmental conditions (temperature— $24\pm2°C$ ; relative humidity—50-70%; 12 h light/dark cycle), housed for one week after their arrival to the animal house for acclimatization. The rats had free access to drinking water and normal pellet diet (NPD) ad libitum until they were assigned to individual groups.

Also the "Principles of laboratory animal care"(NIH publication No. 85-23, revised 1985) were followed, as well as specific national laws where applicable. All experiments were examined and approved by the appropriate ethics committee"

DMN used in this work was synthesized in a fume chamber at the Department of Biochemistry, University of Ibadan, Oyo state, Nigeria, according to the method of Vogel (1971).

A total of 24 rats divided into 4 groups were used. Group 1 served as control, Group 2 received 400mg/kg *Annona muricata* only for seven (7) consecutive days, Group 3 received 400mg/kg *Annona muricata* for 7 consecutive days followed by oral administration of a single dose of 20mg/kg DMN (dissolved in 0.15M NaCl), on day 8 while Group 4 received oral administration of single dose of 20mg/kg DMN (dissolved in 0.15M NaCl) on day 8. Without the use of anticoagulant, all rats were sacrificed on the tenth day of the study by cardiac puncture and blood collected via the ocular vein in either EDTA bottles for hematology or in plain tubes. Blood collected in plain bottles were allowed to stand for 45 min before it was centrifuged at 4,000 rpm for 30 min. Serum was stored at -20° C until analyzed.

#### 2.3. Biochemical assays

Serum total bilirubin was determined using the RANDOX Kit according to themanufacturer's instructions by the method of Jendrassik and Grof (1938). Serum total protein was determined using the RANDOX Kit according to the manufacturer's instructions as described by Tietz (1995) while serum albumin was determined by using the RANDOX Kit according to themanufacturer's instructions based on the Bromocresol green (BCG) method as described by Doumas et al (1971). Serum urea was determined using the RANDOX Kit according to the manufacturer's instructions following the method of Fawcett and Scott (1960) while serum creatinine was determined by using the Jaffe' method. Hematology was carried using full automated blood cell counter PCE -210N (ERMA INC., USA).

#### 2.4. Statistical analysis

Numerical data obtained from the study were expressed as mean value  $\pm$  standard deviation.

Differences between means of control and tested groups were determined using Statistical Package for social scientist (SPSS). A

probability level of less than 5% (P<0.05) was considered significant.

## 3. Results

Table 1 shows the results of the body and relative tissue weights with a marked reduction in body weight gain of DMN administered rats when compared to control rats. However, DMN administered rats pretreated with ethanolic leaf extract of 400mg/kg *Annona muricata* caused an increase in the body weight gain compared to DMN alone administered rats. There was no significant difference in relative weight of kidney between the different treatment groups. On the other hand, there was a significant increase (P < 0.05) in relative liver weight in DMN administered rats pretreated with 400mg/kg *Annona muricata* had a decline in relative liver weight as compared to the DMN alone administered rats which were insignificant.

Table 1: Effect of Annona muricata on Body and Relative Org	gan Weight
in Acute DMN-Induced Toxicity in Rats.	

Treat- ment	Initial body weight (g)	Final body weight (g)	Weight gain (g)	Relative liver weight (%)	Relative kidney Weight (%)
Control (normal saline) AME	168.10±1. 67	190.00±4. 15	21.80±3. 08	3.07±0.0 5 <sup>a</sup>	0.71±0.0 3 <sup>a</sup>
alone (400mg/k g) AME (400mg/k	163.43±2. 87	190.50±6. 02	27.07±3. 15	3.06±0.0 4 <sup>a</sup>	0.68±0.0 3 <sup>a</sup>
g) + DMN (20mg/kg ) DMN	174.40±3. 20	189.43±9. 39	15.03±6. 19	3.42±0.0 7 <sup>b</sup>	0.70±0.0 1ª
alone (20mg/kg )	190.19±2. 06	197.07±5. 16	6.87±3.1 0	$3.48{\pm}0.1$ 0 <sup>b</sup>	0.72±0.1 2ª

Values are expressed as Mean  $\pm$  SD, (n=6), AME = Annona muricata, DMN = Dimethylnitrosamine

The effect of ethanolic leaf extract of *Annona muricata* on acute DMN-induced liver and kidney injury was evaluated by determining the levels of creatinine, urea, total protein, albumin and total bilirubin as shown in Figure 1 - 5. *Annona muricata* to a significant level lowered the levels of creatinine, urea and total bilirubin that were released into serum as a consequence of acute DMN-induced hepatic and renal damage. Pretreatment of the rats with 400mg/kg *Annona muricata* significantly decreased (p<0.05) acute DMN-induced (p<0.05) creatinine, urea and total bilirubin levels when compared to DMN alone group. Also, pretreatment of the rats with *Annona muricata* prior to acute DMN induction significantly increased (p<0.05) total protein and albumin when compared to acute DMN alone group.



Fig. 1: Effect of Annona muricata (AME) on Serum Creatinine in Acute DMN-induced Toxicity in Rats.

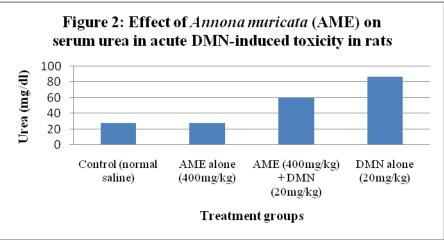

Fig. 2: Effect of Annona muricata (AME) on Serum Urea in Acute DMN-induced Toxicity in Rats.

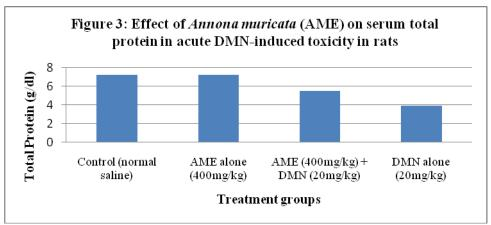

Fig. 3: Effect of Annona muricata (AME) on Serum Total Protein in Acute DMN-induced Toxicity in Rats.

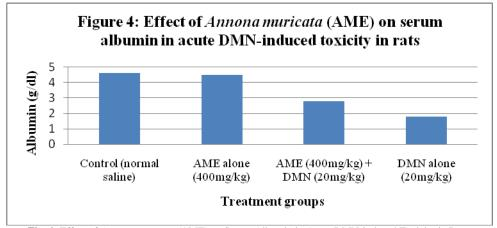

Fig. 4: Effect of Annona muricata (AME) on Serum Albumin in Acute DMN-induced Toxicity in Rats.

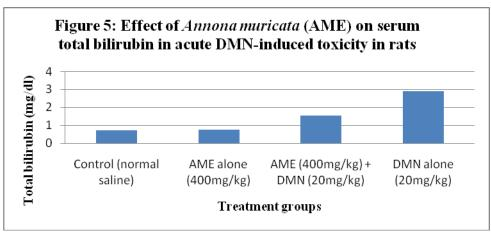

Fig. 5: Effect of Annona muricata (AME) on Serum Total Bilirubin in Acute DMN-induced Toxicity in Rats.

Hematological assessment shows that rats administered DMN had significantly decreased RBC, Hb, PCV, WBC and Plt Count while rats pretreatment with *Annona muricata* significantly increased the hematological parameters compared to rats that received DMN alone.

**Table 2:** Effect of Annona muricata on Haematological Parameters in Acute DMN-Induced Toxicity in Rats.

Treatment groups	WBC (x 10 <sup>3</sup> /บุl)	RBC (x 10 <sup>6</sup> /yl)	Hb (g/dl)	PCV (%)	Plt Count (x 10 <sup>3</sup> /yl)
Con- trol(normal saline)	5.70±0. 33 <sup>a</sup>	6.02±0. 52 <sup>a</sup>	14.6±0.6 6 <sup>a</sup>	50.91±0. 07 <sup>a</sup>	507±42.48 ª
AME alone (400mg/kg) AME	7.97±0. 13 <sup>z</sup>	6.23±0. 22ª	13.83±0. 83ª	48.00±0. 89 <sup>z</sup>	564.33±74 .89 <sup>a</sup>
(400mg/kg) + DMN	3.99±0. 29 <sup>b</sup>	4.91±0. 04 <sup>b</sup>	$9.30{\pm}0.1$ $0^{b}$	28.95±0. 36°	95.00±7.7 1 <sup>b</sup>
(20mg/kg) DMN alone (20mg/kg)	2.50±0. 08 <sup>d</sup>	3.23±0. 12 <sup>d</sup>	8.00±0.3 6 <sup>d</sup>	20.61±1. 43 <sup>d</sup>	41.00±4.3 2 <sup>d</sup>

Values are means  $\pm$  SD; n=3, AME = *Annona muricata* ethanolic extract, DMN = Dimethylnitrosamine, WBC = White blood cells, RBC = Red blood cells, Hb = Hemoglobin, PCV = Packed cell volume, Plt count = Platelet count.

Mean values in each column having different superscript (a, b, c, d, and z) are significantly different (P < 0.05).

### 4. Discussion

In this study, DMN administration caused marked decrease in body weight gain compared to controls. However, pre-treatment with 400mg/kg *Annona muricata* prior to DMN administration caused an increase in the body weight gain compared to DMNalone administered rats. In a similar study, Ismail *et al* (2009) reported decreased feed intake and decreased body weight gain for CCl<sub>4</sub> group compared to control rats. The present study also showed a significant increase in relative liver weight in DMN-administered rats compared to control rats which are in agreement with the results of Patel and Sail (2006) who reported that liver and kidney weight showed significant increase in DMN administered rats compared to the control rats after 48hrs of intoxication. However, pre-treatment with 400mg/kg *Annona muricata* prior to DMN administration led to a decrease of relative liver weight compared to DMN-administered rats. The decrease in relative liver weights in DMN-administered rats pre-treated with *Annona muricata* obtained in this study is similar to that of Sadeek (2011) who reported that daily administration of 8ml/kg beet root or radish juice lead to a significant decline of liver weight/body weight % as compared to CCl<sub>4</sub> alone rats.

In rats administered DMN-alone, the significant increase in total bilirubin level compared to control and extract pre-treated rats gives credence to our previous study where we reported increases in AST, ALT, ALP and GGT (Usunobun, 2014, Usunobun *et al.* 2015). The abnormal high level of serum total bilirubin indicates liver dysfunction and thus damaged structural integrity of the liver.

However, DMN-administered rats orally pre-treated with *Annona muricata* showed significant decrease in total bilirubin level compared to DMN-alone treated rats. Thus, the extracts protected the hepatocytes from DMN-induced injuries. The total bilirubin reduction in the extract pre-treated groups may be due to *Annona muricata* inhibiting effects on cytochome  $P_{450}$  or/and promotion of its glucuronidation (Al-Qarawi *et al.* 2003). Adesanoye & Farombi (2009) in an earlier study, reported hepatoprotective effects of *Vernonia amygdalina* in rats treated with carbon tetrachloride via reduction of bilirubin. The hepato-protective effect of *Annona muricata* leaves may be due to presence of flavonoids, saponins, alkaloids, tannins and ascorbic acid (Usunobun *et al.* 2015, Usunobun & Okolie 2015).

In this study, DMN induced liver damage in rats which was indicated by the decrease in levels of serum albumin and total protein. This study agrees with Ekam *et al* (2012), who reported a significant decrease (P<0.05) in total protein in paracetamol group compared to that of the normal control group. However, pre-treatment of ethanolic leaf extract of 400mg/kg *Annona muricata* significantly protected the rats against DMN-induced hepatotoxicity as evidenced by the significant increase in serum total protein and albumin compared to DMN-alone treated rats. In an earlier study, oral administration of chloroform and ethyl acetate fractions of *Astercantha longifolia* and also silymarin to CCl<sub>4</sub>-treated rats showed significantly increased serum protein level (Muthulingam 2002).

Studies demonstrate that nephrotoxicity induced by chemical agents are one of the consequences of the accumulation of certain metabolites in kidneys (Sener *et al.* 2003). Creatinine, urea and uric acid are major catabolic products of muscle, protein and purine metabolism respectively. Marked increase in serum urea and creatinine noticed in this study in DMN administered rats may be an indication of functional renal damage as the kidney is unable to excrete them. However, *Annona muricata* pre-treatment prior to DMN administration significantly lowered the serum urea and creatinine levels, thus enhancing renal function.

In this study, DMN decreased white blood cells WBCs, Platelets, RBCs, PCV, and Hb in DMN treated group compared to control groups similar to our previous study (Usunobun, 2014). However, pre-treatment with 400mg/kg *Annona muricata* prior to DMN administration significantly (P<0.05) enhanced the hematological parameters, thus indicating that *Annona muricata* improve immunity function and decrease inflammation. Reduction in platelets count in experimental animals has been reported to indicate adverse effect on the oxygen-carrying capacity of the blood as well as thrombopoietin (Li *et al.* 1999, McLellan *et al.* 2003).

The ability of *Annona muricata* leaves to modulate acute DMN toxicity may be probably due to the plant richness in chemical compounds including acetogenins, tannins, phenols and flavo-noids as well as its ability to enhance endogenous enzymic and non-enzymic antioxidants.

#### References

- Al-Qarawi AA, Al-Damegh MA & El-Mougy SA. (2003). Hepatoprotective influence of *Adansonia digitata* pulp. Journal of Herbs, Spices & medicinal plants 10(3), 1-5.<u>http://dx.doi.org/10.1300/J044v10n03\_01</u>.
- [2] Adesanoye OA &Farombi EO. (2009). Hepatoprotective effects of Vernonia amygdalina (astereaceae) in rats treated with carbon tetrachloride. Experimental Toxicology and Pathology 62, 197-206.<u>http://dx.doi.org/10.1016/j.etp.2009.05.008</u>.
- [3] Blench R, & Dendo M. (2007). A History of fruits on the SE Asian MainLand. Paper presented at the EUREAA, Bourgon, 26 September 2006, p. 1–26. Cambridge, UK. http://www.rogerblench.info/RBOP.
- [4] Chang FR (2001). Novel cytotoxic annonaceous acetogenins from Annona muricata. Journal National Productivity 64, 925–931. <u>http://dx.doi.org/10.1021/np010035s</u>.
- [5] Doumas BT, Watson W, & Biggs HC (1971): Albumin standards and the measurement of serum albumin with bromocresol green. Clinica Chimica Acta 31, 87-96.<u>http://dx.doi.org/10.1016/0009-8981(71)90365-2</u>.
- [6] Ekam VS, Johnson JT, Dasofunjo K, Odey MO & Anyahara SE (2012). Total protein, albumin and globulin levels following the administration of activity directed fractions of *Vernonia amygdalina* during acetaminophen induced hepatotoxicity in wistar rats. Annals of Biological Research 3(12), 5590-5594.
- [7] Fawcett JK & Scotte JE (1960) " Arapid and Precise Method for Determination of Urea" Journal of Clinical Pathology 13, 156-157.<u>http://dx.doi.org/10.1136/jcp.13.2.156</u>.
- [8] Gerecke AC & Sedlak D (2003). Precursors of *N*nitrosodimethylamine in natural water. Environmental Science and Technolology 37(7), 1331-1336.<u>http://dx.doi.org/10.1021/es026070i</u>.

- [9] Ismail RSA, El-Megeid AA & Abdel-Moemin AR (2009). Carbon tetrachloride-induced liver disease in rats: the potential effect of supplement oils with vitamins E and C on the nutritional status," GMS German Medical Science 7, 1–10.
- [10] Jendrassik L & Grof (1938): Total and Direct Bilirubin. Biochemistry 7297:81.
- [11] Liaw CC, Chang FR, Lin CY, Chou CJ, Chiu HF, Wu MJ & Wu YC (2002). New cytotoxic monotetrahydrofuran annonaceous acetogenins from *Annona muricata*. Journal of National Productivity 65, 470–475.<u>http://dx.doi.org/10.1021/np0105578</u>.
- [12] Li J, Xia Y &Kuter DJ (1999). Interaction of thrombopoietin with the platelet complements receptor in plasma: binding, internalization, stability and pharmacokinetics. British Journal Haematology 106, 345-349.<u>http://dx.doi.org/10.1046/j.1365-2141.1999.01571.x.</u>
- [13] McLellan SA, McLellan DBL & Walsh TS (2003). Anaemia and red blood cell transfusion in the critically ill patient. Blood Rev 17: 195-208.<u>http://dx.doi.org/10.1016/S0268-960X(03)00018-3</u>.
- [14] Morton J. (1973). Fruits of Warm Climates. Media. Winterville, NC: Creative Resource Systems, Inc pp.75–80.
- [15] Muthulingam M (2002). Studies on the curative efficacy of Astercanthalongifoliaon carbon tetrachloride induced hepatotoxicity in rats. Ph.D.Thesis, Annamalai University.
- [16] Patel VH. & Sail SS (2006).' Effect of different levels of dietary vitamin E On the biochemical alterations induced by Ndimethylnitrosamine intoxication. Journal of Pure & Applied Sciences 14, 53-61.
- [17] Sadeek AE (2011). Protective effect of fresh Juice from red beetroot (*Beta vulgaris* L.) and radish (*Raphanus sativus*L.) against carbon tetrachloride - induced hepatotoxicity in rat models. African Journal of Biological Science 7(1), 69-84.
- [18] Şener G, Şehirli AÖ & Ayanoğlu-Dülger G (2003). Protective effects of melatonin, vitamin E, and N-acetylcysteine against acetaminophen toxicity in mice: a comparative study. Journal Pineal Research 35, 61-8.<u>http://dx.doi.org/10.1034/j.1600-079X.2003.00050.x.</u>
- [19] Tietz NW (1995). Clinical guide to laboratory tests. 3rd (Ed). W.B. Saunders Company Philadelphia. PA Pp518-519.
- [20] U.S. EPA (2002). Integrated Risk Information System. Office of Research and Development (ORD), National Center for Environmental Assessment, Retrieved from: http: //www.epa.gov/ngispgm3/iris /search.htm.
- [21] Usunobun U (2014). Protective effects of Annona muricata ethanolic leaf extract against Dimethylnitrosamine (DMN)-Induced Hepatotoxicity. IOSR Journal of Pharmacy & Biological Sciences 9(4):01-06.
- [22] Usunobun U, Okolie NP, Anyanwu OG, Adegbegi AJ & Egharevba ME (2015). Phytochemical screening and proximate composition of *Annona muricata* leaves. European Journal of Botany, Plant Science & Phytology 2(1), 18-28.
- [23] Usunobun U & Okolie NP (2015). Phytochemical analysis and mineral composition of *Annona muricata* leaves. International Journal of Research & Current Development1(1): 38-42.
- [24] Usunobun U, Okolie PN & Eze GI (2015). Modulatory effect of ethanolic leaf extract of Annona muricata pre-treatment on liver damage induced by Dimethylnitrosamine (DMN) in rats. British Journal of Pharmaceutical Research8(3): 1-9.http://dx.doi.org/10.9734/BJPR/2015/19841.
- [25] Vogel AI (1971). A textbook of practical organic Chemistry including qualitative organic analysis. Longman group limited, London. Pp 426.